



# International Journal of Pediatric Health Care & Advancements (IJPA) ISSN 2572-7354

# Hepatic Hydrothorax - Rare Complication in Pediatrics

Case Report

Tuan DM¹, Nhung BT¹, Tran NTN¹\*, Hoan NTM¹, Hoa LT¹, Nga NT¹, Hoa NPA², Ninh TP³, Dung LT⁴

- <sup>1</sup> Respiratory Department of Vietnam National Hospital of Pediatrics, Vietnam.
- <sup>2</sup> Hepatobiliary Department of Vietnam National Hospital of Pediatrics, Vietnam.
- <sup>3</sup> Image Department of Vietnam National Hospital of Pediatrics, Vietnam.
- <sup>4</sup> Resident Doctor of Vietnam National Hospital of Pediatrics, Vietnam.

#### **Abstract**

Pleural perfusion due to cirrhosis isn't rare in adult, but in pediatrics, it's uncommon complication. We present a 9 months old girl with recurrent right pleural effusion. The formation of pleural fluid in this patient was a result of fluid movement from peritoneal to pleural space across diaphragmatic defects. This mechanism was proved.

Keywords: Hepatic Hydrothorax; Crirrhosis.

#### \*Corresponding Author:

Nguyen Thi Ngoc Tran,

Respiratory Department of Vietnam National Hospital of Pediatrics, Vietnam.

E-mail: dr.ngoctran259@yahoo.com.vn

Received: August 18, 2015 Accepted: November 24, 2015 Published: November 25, 2015

Citation: Tran NTN et al., (2015) Hepatic Hydrothorax – Rare Complication in Pediatrics. Int J Pediat Health Care Adv. 2(2), 10-12.

doi: http://dx.doi.org/10.19070/2572-7354-150004

**Copyright: Tran NTN**<sup>©</sup> 2015. This is an open-access article distributed under the terms of the Creative Commons Attribution License, which permits unrestricted use, distribution and reproduction in any medium, provided the original author and source are credited.

#### **Case Presentation**

9 months old girl was detected right pleural effusion in a periodic examination.

## Pre-medical history

Normal delivery, persistent jaundice after birth. When she was 4 months old, she was diagnosed hydrocephalus, and operated to place ventriculoperitoneal shunt. At 6 months of age, she was diagnosed CMV hepatitis/cholestatic jaundice and treated with Gancyclovir.

#### Examine

She had diminished breath sounds in lower lobar of right lung, no crackle rales, no dyspnea, no cough. A cardiovascular examination was normal. An infectious status was unremarkable. Edema wasn't noted. Liver was 2 cm and spleen was 1 cm under costal margin. She had cholestatic jaundice with yellow stool, no petechiae, no red spider-like blood vessels on the skin.

#### Investigations

Blood Cells Count	Results
White Blood Count (G/L)	10,12
Neutrophil (%)	29,4
Lymphocyte (%)	55,5
Monocyte (%)	11,2
Eosinophil (%)	3,3
Basophil	0,6
Red Blood Count (T/L)	3,26
Hemoglobin (g/l)	82
Hematocrite (%)	25
Platelet (G/L)	228

Chest-Xray: Right pleural effusion (Figure 1).

Figure 1. Chest- Xray

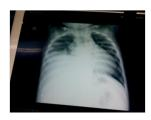

**Abdomen-Xray:** Ventriculoperitoneal shunt valve was too close to the right diaphragm (Figure 2).

Figure 2: Abdomen-Xray

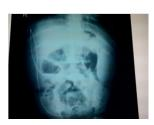

Cardiovascular ultrasound: Mild tricuspid regurgitation, mild pulmonary hypertension. Cranial CT scan: Mild ventricular dilation.

Pleural Fluid Test	Result
Colour	Yellow, clear (as bilirubin)
White Blood Cell Count	130
(per mm3)	
Neutrophil (%)	1
Lymphocyte (%)	19
Monocyte (%)	10
Retinal cells (%)	36
Epithelial cells (%)	34
Protein (g/l)	19,3
Glucose (mmol/l)	6,3
LDH (U/I)	200
Amylase (U/I)	9,7
Total Bilirubin (mmol/l)	61
Direct Bilirubin (mmol/l)	30,8
PCR Tubeculosis (3 times)	negative
PCR Mycoplasma	negative
Gram stain	negative
Bacterial Culture	negative

Serum protein: 67 g/l, Albumin: 35g/l. Amylase serum: 35 U/L. GOT: 428 U/L, GPT 256 U/L, total bilirubin: 209, direct: 104 mcmol/l. PT: 68%, Ure: 5,3 mmol/l, Creatinin: 80 mcmol/l, blood PCR CMV(-), CMV IgG(+), CMV IgM (-).

#### Initial treatment

The patient was treated with antibiotic, pleural effusion drainage (3 times because of recurrence) (Figure 3).

Figure 3: Process of the right pleural effusion on ultrasound.

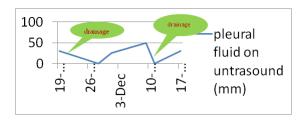

Then she was operated to replace AP shunt (because we suspected that ectopic position of AP valve might cause pleural effusion) and found nodes on the liver surface.

Liver biopsy showed: Grade IV cirrhosis (Figure 4).

Figure 4: Liver biopsy (grade IV cirrhosis).

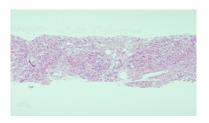

*More investigation:* Injected <sup>99m</sup>Tc into patient's abdomen (Figure 5); 2 hours later, <sup>99m</sup>Tc was found in right pleural (Figrue 6).

Figure 5. After injection 99mTc into abdomen.

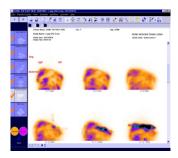

Figure 6. 2 hours later: 99mTc in right pleural capacity.

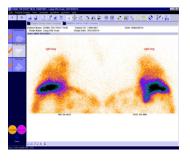

*Final diagnosis:* Hepatic Hydrothorax Treatment with diuretic (furosemide and spironolactone, sandostatin, salt restrict diet) and she got better.

#### Discussion

Hepatic hydrothorax is defined as a pleural effusion, in patients with cirrhosis without any other underlying primary cardiopulmonary and pulmonary causes [1]. This complication occurs about 4-10% of patients with cirrhosis [2]. In most cases (85%) hepatic hydrothorax develops on the right side, with 13% of cases occurring on the left side and 2% bilateral [2]. Mechanism is the passage of a large amount of ascites from the peritoneal to the pleural cavity through diaphragmatic defects. Typically, the defects are smaller than 1 cm and tend to occur on the right side, and sometimes, just observed by microscopy [3]. Many studies using <sup>99m</sup>Tc-human Albumin or <sup>99m</sup>Tc-sulfur colloid and dye studies that show an unidirectional passage of these markers from the abdominal to the pleural cavity in the first 24 hours after administration [4, 5].

### Treatment

Salt restrict diet, diuretics (furosemide and spironolactone). If not response to treatment, alternative treatment was octreotide, TIPS procedure, liver transplant [6].

#### Conclusion

In pediatrics, hepatic hydrothorax is a rare condition. In addition, in this patient, sign and symptoms of cirrhosis weren't clear. Diagnosis cirrhosis based on liver biopsy more than clinical finding. Therefore, she wasn't diagnosed and treated probably at the initial time. However, there were still some problem in this patient we haven't good understood, such as the cause of cirrhosis and relationship between hydrocephalus and hepatitis/cirrhosis.

# References

- [1]. Morrow CS, Kantor M, Armen RN (1958) Hepatic hydrothorax. Ann Internal Med 49(1): 193-203.
- [2]. Lazaridis KN, Frank JW, Krowka MJ, Kamath PS (1999) Hepatic hydrothorax: pathogenesis, diagnosis, and management. Am J Med 107(3): 262-267.
- [3]. Emerson P, Davies JH (1955) Hydrothorax complicating ascites. Lancet. 268(6862): 487-488.
- [4]. Rubinstein D, McInnes IE, Dudley FJ (1985) Hepatic hydrothorax in the absence of clinical ascites: diagnosis and management. Gastroenterology 88(1 Pt 1): 188-191.
- [5]. Benet A, Vidal F, Toda R, Siurana R, De Virgala CM, et al. (1992) Diagnosis of hepatic hydrothorax in the absence of ascites by intraperitoneal injection of 99m-Tc-Fluor colloid. Postgrad Med J 68(796): 153.
- [6]. Kiafar C, Gilani N (2008) Hepatic hydrothorax: Current concepts of pathophysiology and treatment options. Ann Hepatol 7(4): 313-320.