

# International Journal of Reproduction, Fertility & Sexual Health (IJRFSH) ISSN: 2377-1887

# Validity of Ultrasound in diagnosis of Abnormal Placental Adherence at Third Trimester of Pregnancy

Case Report

Mawaldi L1\*, Sultan S1, Al Zahrani M1, Al Ghtani N1, Ahmed AE2

<sup>1</sup>Department of Gynecology and Obstetrics, King Abdulaziz Medical City, Ministry of National Guard, Riyadh, Kingdom of Saudi Arabia. <sup>2</sup>College of Public Health and Health Informatics, King Saud Bin Abdulaziz University for Health Sciences, Riyadh, Kingdom of Saudi Arabia.

#### Abstract

**Objective:** To assess the value of ultrasound in diagnosis of abnormal adherent placenta in third trimester of pregnancy, which causes a life threatening maternal hemorrhage.

**Methods:** A retrospective cohort observational study of (68) patients in Ob/Gyn Department within five years, from the first of January 2009 to the last of December 2014 during their cesarean section found to be placenta accreta, increta, or perc reta at 28 weeks and above, and to compare the finding with their finding of ultrasound antenatally, and the histopathology after surgery.

**Results:** The surgery findings revealed that 49(72.1%) of the women had adherent placenta, 58(85.3%) had abnormal placentation by ultrasound, whereas only 10(14.7%) normal. 36(52.9%) confirmed by histopathology exam (15 acreta, 15 accreta increta, and 6 acreta precreta). The ultrasound findings revealed an area under the curve (AUC) of 53.8%, sensitivity of 88.9%, and specificity of only 18.8% while gave unsatisfactory agreement (55.9%) with histopathology exam, ultrasound failed to detect normal findings in 26 cases.

**Conclusion:** The ultrasound examination is available, cheap, and easy to use, but it is not specifically reliable in diagnosis of abnormal adherent placenta in third trimester of pregnancy.

Keywords: Placenta Accrete; Increta; Percreta.

# Introduction

Placenta accreta refers to an abnormality of placental implantation in which the anchoring placental villi attach to myometrium rather than decidua, resulting in a morbidly adherent placenta and massive hemorrhage. Placenta increta (chorionic villi penetrate into the myometrium) and placenta percreta (chorionic villi penetrate through the myometrium to the uterine serosa or adjacent organs). The pathogenesis is primarily attributed to defective decidualization of the implantation site [1-3]. The marked increase has been attributed due to increase the prevalence of cesarean delivery in recent years [4], or related to any previous uterine surgery, allows the placenta to attach directly to the myometrium [5, 6]. The frequency of placenta accreta increases with an increasing number of cesarean deliveries as follows [7, 8]: No previous cesarean birth 1- 5%, One cesarean birth 11- 25 %, Two previous cesarean birth 35-47%, Three previous cesarean births 40%, and Four or more previous cesarean births 50 - 67% [9]. Other risk factors include a history of uterine surgery: myomectomy, removal of intrauterine adhesions, cornual resection of ectopic pregnancy, curettage, and maternal age greater than 35 years [10, 11]. The most common diagnostic image used for evaluating the placental position is trans-abdominal, and trans-vaginal ultrasound [12-15]. In the second and third trimesters [16, 17]: A loss of placental homogeneity, suggestive of placenta accreta which is replaced by intraplacental sonolucent spaces, and loss or thinning of the normal hypoechoic area behind the placenta, and loss or disruption of the normally continuous white line representing the bladder wall-uterine serosa interface, bulging of the placenta into the posterior wall of the bladder [18].

In a 2014 review and meta-analysis of 18 studies totaling 1010 pregnancies at risk for placenta accreta, magnetic resonance imaging (MRI) had high diagnostic accuracy for detection of placenta

#### \*Corresponding Author:

Dr. Mawaldi L,

Department of gynecology and obstetrics, King abdulaziz medical city, Ministry of national guard, Riyadh- Kingdom of Saudi Arabia. Tel: 00966502826134 E-mail: mawaldil@ngha.med.sa

**Received:** April 14, 2016 **Accepted:** May 18, 2016 **Published:** May 23, 2016

Citation: Mawaldi L, Sultan S, Al Zahrani M, Al Ghtani N, Ahmed AE (2016) Validity of Ultrasound in diagnosis of Abnormal Placental Adherence at Third Trimester of Pregnancy. Int J Reprod Fertil Sex Health, S1:003, 12-16. doi: http://dx.doi.org/10.19070/2377-1887-S101003

**Copyright: Mawaldi L**<sup>©</sup> 2016. This is an open-access article distributed under the terms of the Creative Commons Attribution License, which permits unrestricted use, distribution and reproduction in any medium, provided the original author and source are credited.

Mawaldi L, Sultan S, Al Zahrani M, Al Ghtani N, Ahmed AE (2016) Validity of Ultrasound in diagnosis of Abnormal Placental Adherence at Third Trimester of Pregnancy. Int J Reprod Fertil Sex Health, S1:003, 12-16. accreta: sensitivity 94.4 percent (95% CI 86.0-97.9), specificity 84 percent (95% CI 76.0-89.8), positive likelihood ratio 5.91 (95% CI 3.73-9.39), and negative likelihood ratio 0.07 (95% CI 0.02-0.18) [19]. MRI can be more useful than ultrasound in two clinical scenarios:1- Evaluation of a possible posterior placenta accreta because the bladder cannot be used to help clarify the placental-myometriom interface, and 2- Assessment of the depth of myometriom, and parametriom involvement, and bladder involvement [20, 21]. Our study will focus on the validity of ultrasound in diagnosis of adherent placenta in our department.

## Methods

A retrospective cohort observational study of (68) patients in Ob/Gyn Department within five years, from the first of January

2009 to the last of December 2014 during their cesarean section found to be placenta accreta, increta, or percreta at 28 weeks and above, comparing the finding with their finding of ultrasound antenatally, and the histopathology after surgery.

### Statistical Analysis

The data were analyzed using IBM SPSS software V22. The association between abnormal surgery findings, and women characteristics was assessed using the Chi-square/Fisher's Exact test for categorical variables. The test findings were categorized into normal and abnormal (moderate-to-severe). Reference to histopathology examinations, the accuracy measurements for ultrasound, and surgery findings were evaluated by area under the curve, sensitivity, specificity, positive predictive value, negative predictive

Table 1. Abnormal s	surgery findir	igs and patients'	characteristics.
---------------------	----------------	-------------------	------------------

		Over N=		Abnormal 49(72.1%)		Normal 19(27.9%)		
Characteristics		n	%	n	%	n	%	Р
Gestational age	< 37 ≥ 37	49 19	72.1 27.9	39 10	79.6 52.6	10 9	20.4 47.4	0.026*
Age	<35 ≥35	26 42	38.2 61.8	19 30	73.1 71.4	7 12	26.9 28.6	0.883
No. Caesarean section	<3 ≥3	27 41	39.7 60.3	22 27	81.5 65.9	5 14	18.5 34.1	0.16
Previous uterine surgery	Yes No	25 43	36.8 63.2	17 32	68 74.4	8 11	32 25.6	0.57
Antenatal bleeding	Yes No	36 32	52.9 47.1	29 20	80.6 62.5	7 12	19.4 37.5	0.098
Emergency Bleeding	Yes No	31 37	45.6 54.4	26 23	83.9 62.2	5 14	16.1 37.8	0.047*
Elective	Yes No	37 31	54.4 45.6	23 26	62.2 83.9	14 5	37.8 16.1	0.047*
Management of placenta	Yes No	35 33	51.5 48.5	34 15	97.1 45.5	1 18	2.9 54.5	0.001*
Hysterectomy	Yes No	29 39	42.6 57.4	28 21	96.6 53.8	1 18	3.4 46.2	0.001*
Bladder involvement	Yes No	16 52	23.5 76.5	16 33	100 63.5	0 19	0 36.5	0.003*
In labor	Yes No	30 38	44.1 55.9	25 24	83.3 63.2	5 14	16.7 36.8	0.066
PPH-BT	Yes No	60 8	88.2 11.8	48 1	80 12.5	12 7	20 87.5	0.001*
ICU required	Yes No	16 52	23.5 76.5	15 34	93.8 65.4	1 18	6.3 34.6	0.029*
uterine artery emboliza- tion	Yes No	5 63	7.4 92.6	5 44	100 69.8	0 19	0 30.2	0.312
Internal iliac artery liga- tion	Yes No	20 48	29.4 70.6	18 31	90 64.6	2 17	10 35.4	0.033*
Internal iliac artery bal- looning	Yes No	39 29	57.4 42.6	23 26	59 89.7	16 3	41 10.3	0.005*
Ultrasound findings	Abnormal Normal	58 10	85.3 14.7	39 10	67.2 100	19 0	32.8 0	0.052
Histopathology findings	Abnormal Normal	36 32	52.9 47.1	35 14	97.2 43.8	1 18	2.8 56.3	0.001*

\* Chi-square test/ Fisher's exact test is significant at  $\alpha = 0.05$ .

Mawaldi L, Sultan S, Al Zahrani M, Al Ghtani N, Ahmed AE (2016) Validity of Ultrasound in diagnosis of Abnormal Placental Adherence at Third Trimester of Pregnancy. Int J Reprod Fertil Sex Health, S1:003, 12-16. value, and agreement.

### Results

A total of 68 women was our sample, the mean of age was 35.6 years ( $\pm$  SD 3.9), between 23 to 45 years fulfilled the study criteria. The mean gestational age was 34.8 weeks ( $\pm$  SD 2.6) with a range between 28 - 38 weeks. Of the sample, 61.8% were aged more than 35 years old, 72.1% had gestational age less than 37 weeks; 60.3% had three or more prior caesarean sections. Other characteristics are shown in Table 1.

The surgery findings revealed that 49(72.1%) of the women had abnormal placentation. Most women 58(85.3%) had confirmed ultrasound results, whereas only 10(14.7%) had normal ultrasound results. 36(52.9%) of the women were classified as having abnormal results by histopathology examinations. Of the 36 abnormal findings, histopathology examinations revealed 15 acreta, 15 acreta increta, and 6 acreta precreta.

Subgroup analyses were performed using Chi-square/Fisher's Exact test Table 1. Percentage of abnormal placentation in surgery finding was higher in women with gestational age less than 37 weeks than women with gestational age 37 weeks or more (79.6% vs 52.6%, P=0.026). Percentage of abnormal placentation in surgery finding significantly increased with bleeding emergency (83.9% vs 62.2%, P=0.047). Extra management required to remove the placenta with the group of abnormal placentation in surgery (97.1% vs 45.5%, P=0.001). Hysterectomy was required in the group of abnormal placentation (96.6% vs 53.8%, P=0.001). Internal iliac artery ballooning performed in 39 cases (P=0.005), and internal iliac artery ligation in 20 cases (P=0.033), whereas

uterine artery embolization were performed in 5 cases only.

Bladder involvement in the group of abnormal placentation in surgery, was observed in (100%) compared to (63.5%) in normal group (P=0.003). Postpartum hemorrhage, and blood transfusion were observed in the group of abnormal placentation in surgery, compared with normal (80% vs 12.5%, P=0.001). ICU admission required in the group of abnormal placentation in surgery (93.8% vs 65.4% in normal, P=0.029).

### Discussion

The area under the curve, sensitivity, specificity, positive predictive value (PPV), negative predictive value (NPV), and the agreement for ultrasound, and surgery findings reference to histopathology examinations are shown in Table 2. The ultrasound findings revealed an area under the curve (AUC) of 53.8%, sensitivity of 88.9%, and specificity of only 18.8% while gave unsatisfactory agreement (55.9%) with histopathology examination.

The surgery findings tend to have better discriminative ability than ultrasound findings with an area under the curve (AUC) of 76.7%, sensitivity 97.22%, and specificity 56.25% while gave satisfactory agreement (78%) with histopathology examination. Furthermore, the ultrasound and surgery findings were assessed by the receiver-operating characteristic (ROC) curve in Figure 1. revealed the surgery was better than ultrasound in detecting abnormal placentation.

In Table3 : The ultrasound reference to surgery findings, revealed an area under the curve (AUC) of 60.2%, sensitivity of 79.6%, and specificity of only 0.0%, positive predictive value (PPV)

	Ultrasound findings	Surgery findings
Accuracy		
AUC (95%CI)	53.8%(40.0%- 67.7%)	76.7%(64.8% - 88.6%)
Sensitivity (95%CI)	88.9%(73.9%- 96.9%)	97.22%(85.5% - 99.9%)
Specificity (95%CI)	18.8% (7.2% - 36.4%)	56.25% (37.7% -73.6%)
PPV (95%CI)	55.2% (41.5% - 68.3%)	71.43% (56.7% - 83.4%)
NPV (95%CI)	60.0 % (26.2% - 87.8%)	94.74% (74.0% - 99.9%)
Agreement		•
Overall agreement %	55.90%	78.0%
Kappa (P-value)	0.09 (P-value=0.375)	0.55 (P-value=0.001)

Table 2. Accuracy measurements for ultrasound and surgery findings reference to Histopathology Findings.

AUC = Area Under the Curve; PPV= Positive Predictive Value; NPV Negative Predictive Value

	Ultrasound findings
Accuracy	
AUC (95%CI)	60.2%(46.3%-74.1%)
Sensitivity (95%CI)	79.6%(65.7%- 89.8%)
Specificity (95%CI)	0%(0.0% - 17.7%)
PPV (95%CI)	67.2% (53.7% - 79.0%)
NPV (95%CI)	0.0 % (0.0% - 30.9%)
Agreement	
Overall agreement %	57.40%
Kappa (P-value)	-0.2 (P-value=0.033)

AUC =Area Under the Curve; PPV= Positive Predictive Value; NPV Negative Predictive Value

67.2%, and negative predictive value (NPV) 0.0%, with unsatisfactory agreement 57.4%. So the ultrasound is not a specific medical image reliable for diagnosis of abnormal placental adherence at third trimester of pregnancy, could be because of over diagnosis report of positive finding. In Table 4: Ultrasound findings vs Surgery findings Cross-tabulation, revealed 39 cases reported by ultrasound as abnormal and confirmed by surgery (True positive), while 19 cases counted as abnormal by ultrasound and found to be normal during surgery (False positive), 10 cases reported as normal by ultrasound found to be abnormal during surgery (False negative), none of the cases found to be normal during surgery (True negative). In Table 5: Ultrasound findings vs Histopathology findings Cross-tabulation. Of 32 normal cases, ultrasound failed to detect normal findings in 26 cases. In Table 6: Surgery findings vs Histopathology findings Cross-tabulation, 14 normal cases from 32 normal cases were counted as abnormal during surgery, could be due to difficulty during removal of placenta.

## Conclusion

The ultrasound examination is available, cheap, and easy to use, but it is not specifically reliable in diagnosis of abnormal adherent placenta in third trimester of pregnancy.

# Figure 1. Receiver-operating characteristic (ROC) curve for ultrasound and surgery findings.

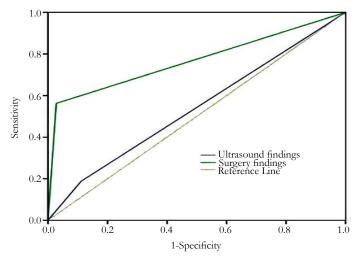

Table 4. Ultrasound findings \*Surgery findings Cross-tabulation.

		Surgery f	Total		
			Abnormal	Normal	Totai
	Abacamal	Count	TP=39	FP=19	58
Ultrasound	Abnormai	% within Surgery findings	79.6%	100.0%	85.3%
findings	Normal	Count	FN=10	TN=0	10
INOrmai	% within Surgery findings	20.4%	0.0%	14.7%	
T- +-1		Count	49	19	68
Total	% within Surgery findings		100.0%	100.0%	100.0%

Table 5. Ultrasound fin	dings * H	istopathology	findings	Cross-tabulation.
	- <b>-</b>			

			Histopathology findings		Total
			Abnormal	Normal	
Ultrasound	Abnormal	Count % within Histopathology findings	32 88.90%	26 81.30%	58 85.30%
findings	Normal	Count % within Histopathology findings	4 11.10%	6 18.80%	10 14.70%
Count   % within Histopathology findings		36	32	68	
		Histopathology findings	100.00%	100.00%	100.00%

Table 6. Surgery findings \* Histopathology findings Cross-tabulation.

			Histopathology findings		Total
			Abnormal	Normal	
Surgery	Abnormal	Count	35	14	49
findings		% within Histopathology findings	97.20%	43.80%	72.10%
	Normal	Count % within Histopathology findings	1 2.80%	18 56.30%	19 27.90%
Total	Count		36	32	68
	% within Histopathology findings		100.00%	100.00%	100.00%

### References

- Tantbirojn P, Crum CP, Parast MM (2008) Pathophysiology of placenta creta: the role of decidua and extravillous trophoblast. Placenta 29(7): 639-645.
- [2]. Miller DA, Chollet JA, Goodwin TM (1997) Clinical risk factors for placenta previa-placenta accreta. Am J Obstet Gynecol 177(1): 210-214.
- [3]. Wu S, Kocherginsky M, Hibbard JU (2005) Abnormal placentation: twentyyear analysis. Am J Obstet Gynecol 192(5): 1458-1461.
- [4]. Read JA, Cotton DB, Miller FC (1980) Placenta accreta: changing clinical aspects and outcome. Obstet Gynecol 56(1): 31-34.
- [5]. Khong TY. The pathology of placenta accreta, a worldwide epidemic. J Clin Pathol 2008; 61:1243.
- [6]. Jauniaux E, Jurkovic D (2012) Placenta accreta: pathogenesis of a 20<sup>th</sup> century iatrogenic uterine disease. Placenta 33(4): 244-251.
- [7]. Clark SL, Koonings PP, Phelan JP (1985) Placenta previa/accreta and prior cesarean section. Obstet Gynecol 66(1): 89-92.
- [8]. Silver RM, Landon MB, Rouse DJ, et al. (2006) Maternal morbidity associated with multiple repeat cesarean deliveries. Obstet Gynecol 107(6): 1226-1232.
- [9]. Cunningham FG, Bangdiwala S, Brown SS, Dean TM, Frederiksen M, et al. (2010) National Institutes of Health Consensus Development Conference Statement: Vaginal Birth After Cesarean: New Insights March 8-10, 2010. Obstetrics & Gynecology 115(6): 1279–1295.
- [10]. Nageotte MP (2014) Always be vigilant for placenta accreta. Am J Obstet Gynecol 211(2): 87-88.
- [11]. Timor-Tritsch IE, Monteagudo A, Cali G, et al. (2014) Cesarean scar pregnancy is a precursor of morbidly adherent placenta. Ultrasound Obstet Gynecol 44(3): 346-353.
- [12]. Comstock CH (2005) Antenatal diagnosis of placenta accreta: a review. Ultrasound Obstet Gynecol 26(1): 89-96.
- [13]. Warshak CR, Eskander R, Hull AD, et al. (2006) Accuracy of ultrasonography and magnetic resonance imaging in the diagnosis of placenta accreta. Obstet Gynecol 108(1): 573-581.

- [14]. D'Antonio F, Iacovella C, Bhide A (2013) Prenatal identification of invasive placentation using ultrasound: systematic review and meta-analysis. Ultrasound Obstet Gynecol 42(5): 509-517.
- [15]. Bowman ZS, Eller AG, Kennedy AM, et al. (2014) Accuracy of ultrasound for the prediction of placenta accreta. Am J Obstet Gynecol 211(12): 177. e1-7.
- [16]. Finberg HJ, Williams JW (1992) Placenta accreta: prospective sonographic diagnosis in patients with placenta previa and prior cesarean section. J Ultrasound Med 11(7): 333-343.
- [17]. Guy GP, Peisner DB, Timor-Tritsch IE (1990) Ultrasonographic evaluation of uteroplacental blood flow patterns of abnormally located and adherent placentas. Am J Obstet Gynecol 163(3): 723-727.
- [18]. Ballas J, Pretorius D, Hull AD, et al. (2012) Identifying sonographic markers for placenta accreta in the first trimester. J Ultrasound Med 31(11): 1835-1841.
- [19]. D'Antonio F, Iacovella C, Palacios-Jaraquemada J, et al. (2014) Prenatal identification of invasive placentation using magnetic resonance imaging: systematic review and meta-analysis. Ultrasound Obstet Gynecol 44(1): 8-16.
- [20]. Maldjian C, Adam R, Pelosi M, et al. (1999) MRI appearance of placenta percreta and placenta accreta. Magn Reson Imaging 17(7): 965-971.
- [21]. Kirkinen P, Helin-Martikainen HL, Vanninen R, Partanen K (1998) Placenta accreta: imaging by gray-scale and contrast-enhanced color Doppler sonography and magnetic resonance imaging. J Clin Ultrasound 26(2): 90-94.

Special Issue on

"Pregnancy and its complications"

Edited by: Chao Tong, Chongqing Medical University, China. E-mail: chaotongcqmu@163.com